Fig.22



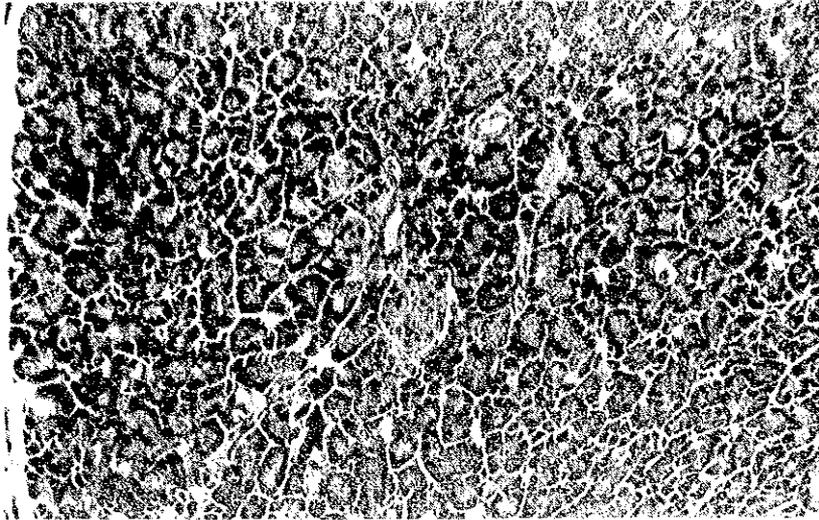

pancreas

alfalfa group

Fig.23



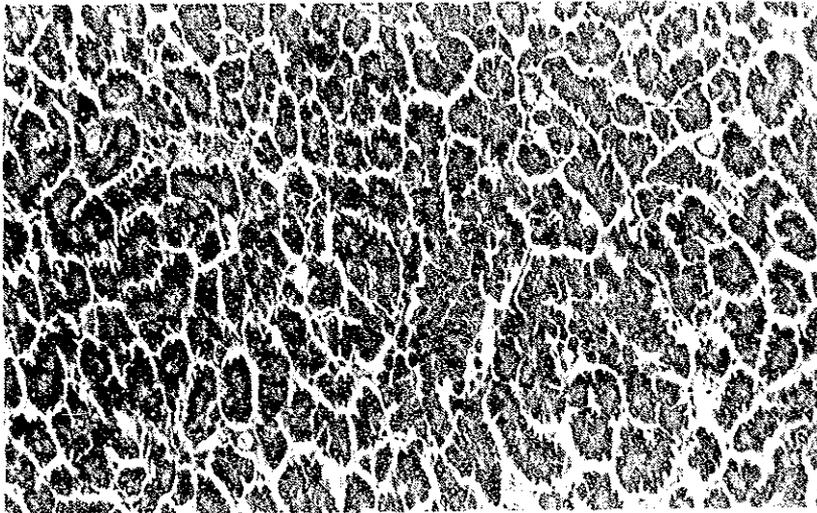

silage group

Fig.24



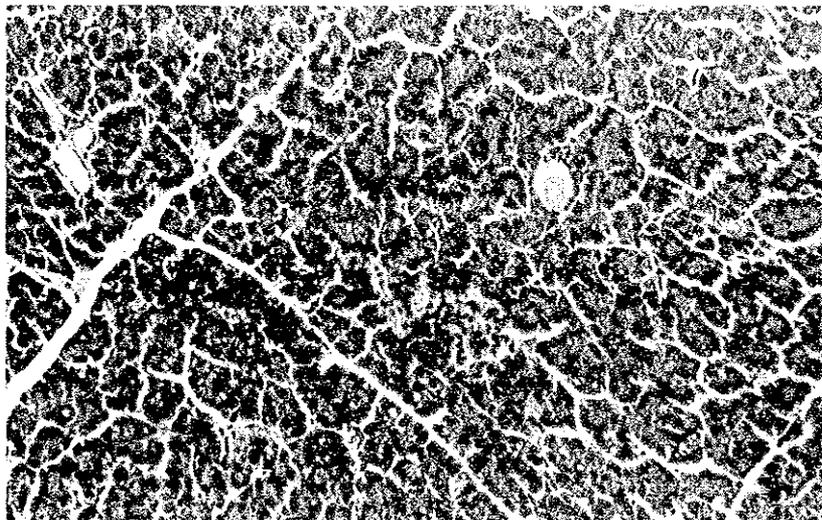

haylage group

Fig.25



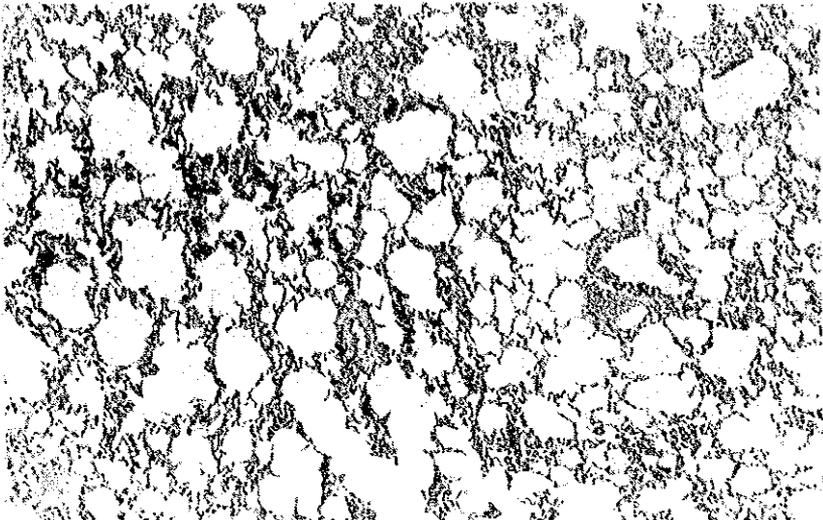

lung

alfalfa group

Fig.26



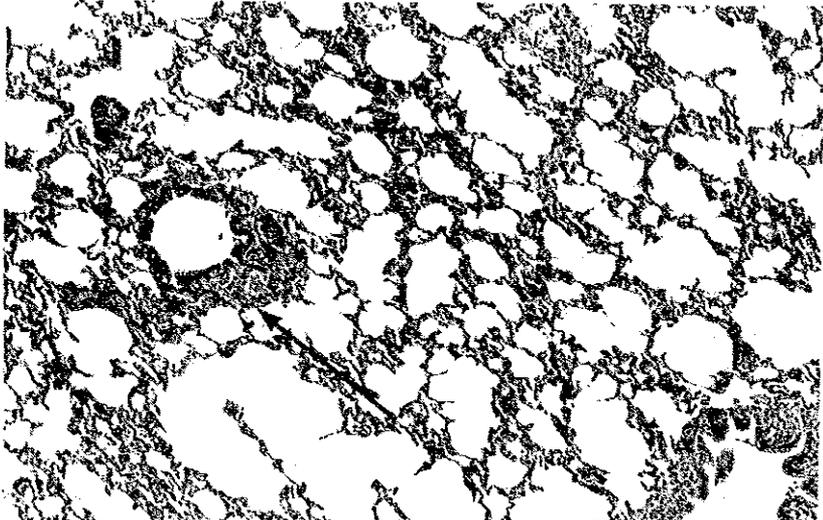

silage group

Fig.27



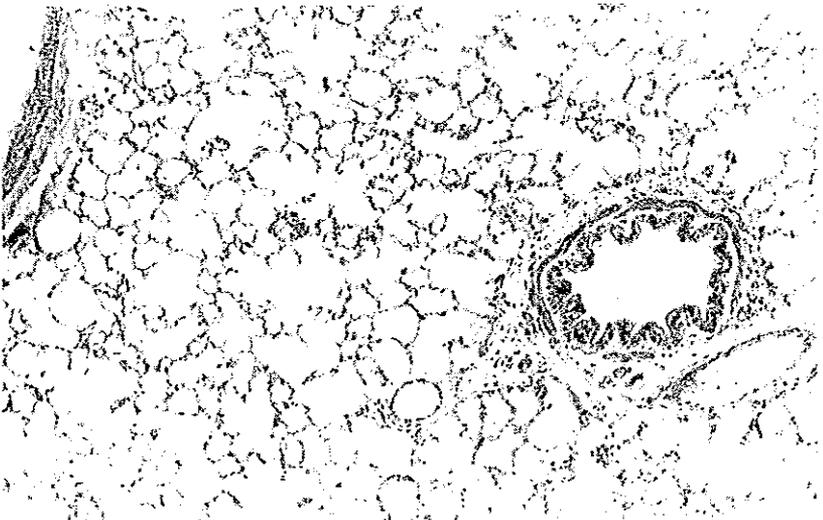

haylage group

Fig.28



kidney

alfalfa group

Fig.29



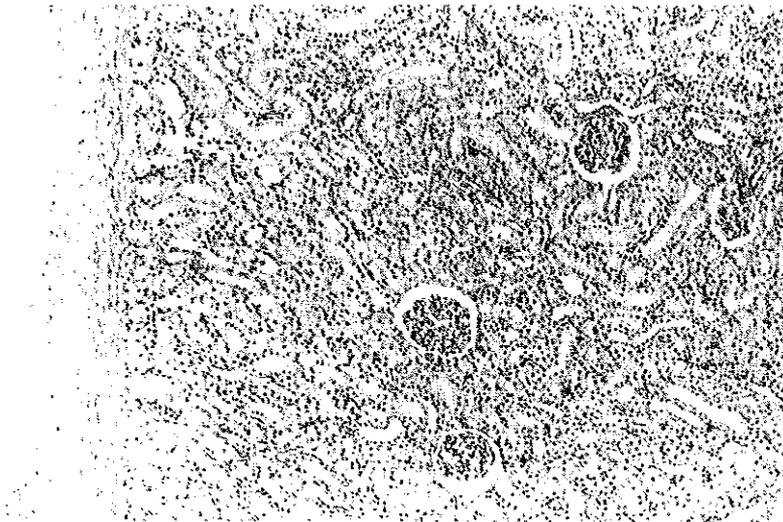

silage group

Fig.30



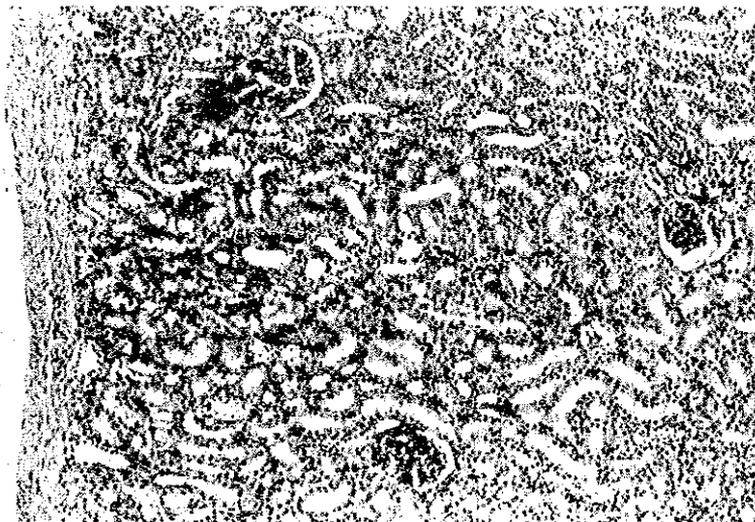

haylage group

Fig.31



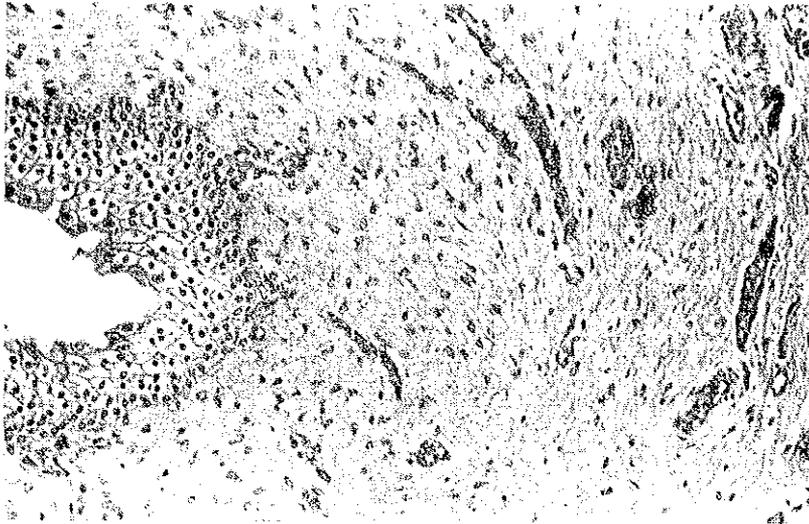

alfalfa group

bladder

Fig.32



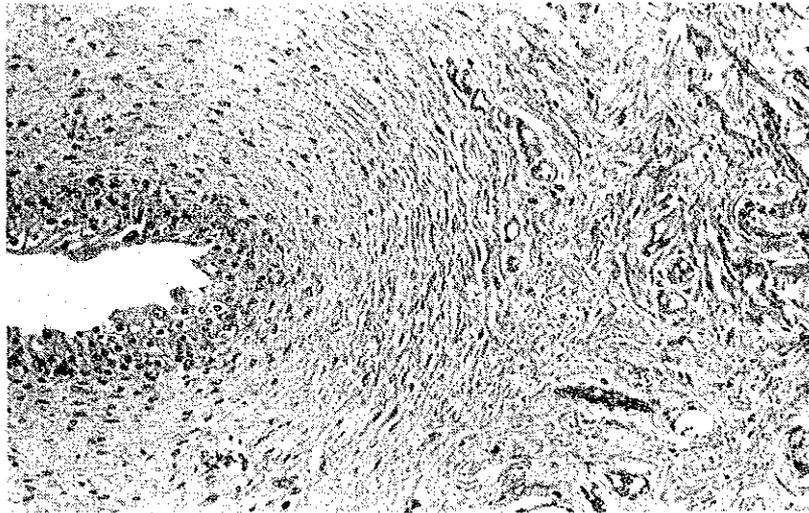

silage group

Fig.33



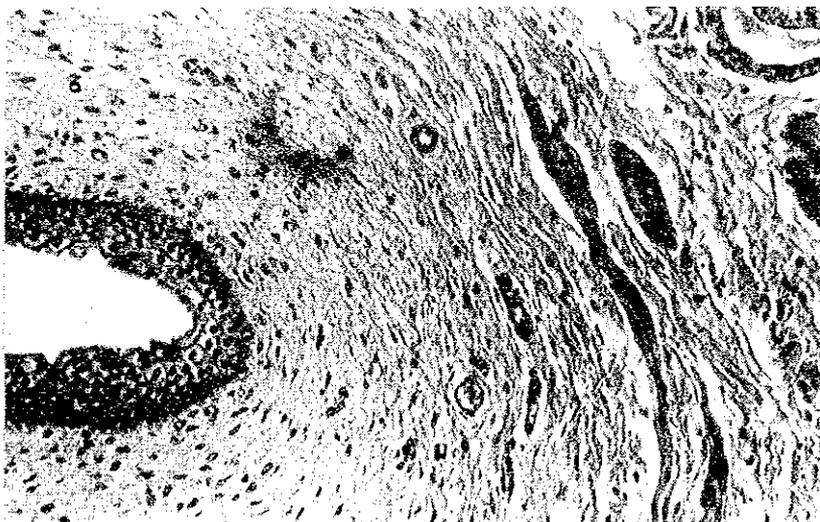

haylage group

Fig. 34



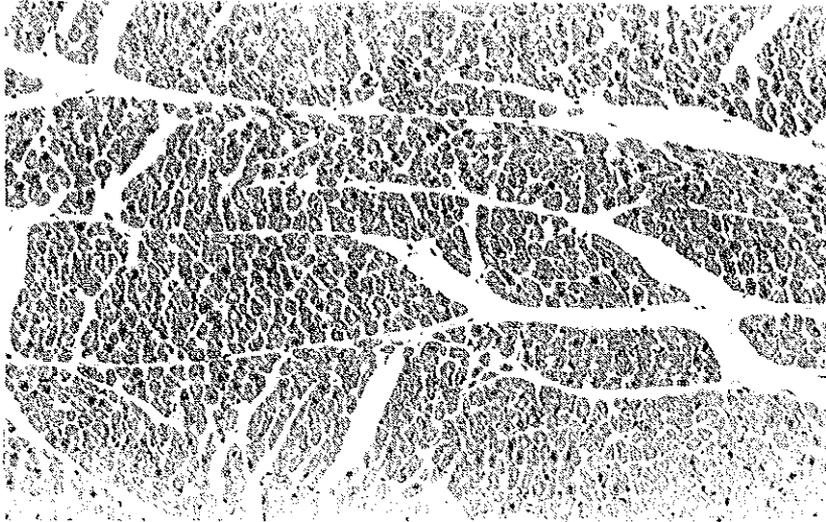

myocardium

alfalfa group

Fig. 35



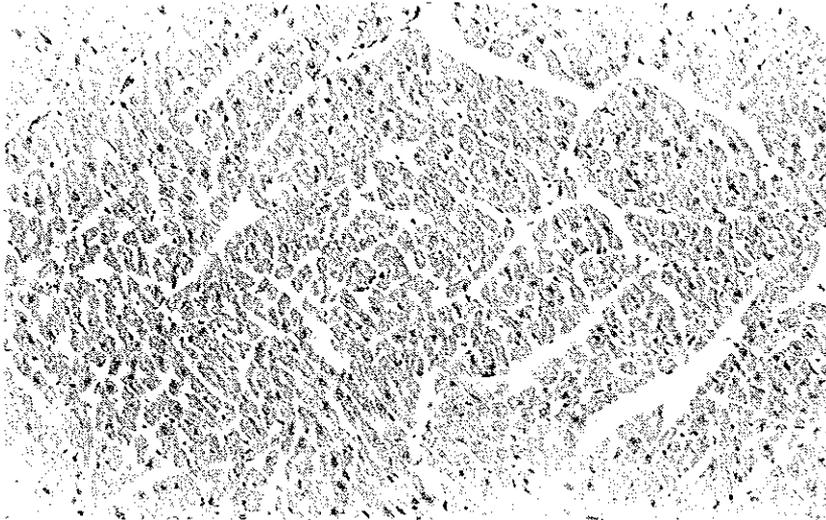

silage group

Fig. 36



haylage group

Fig. 37



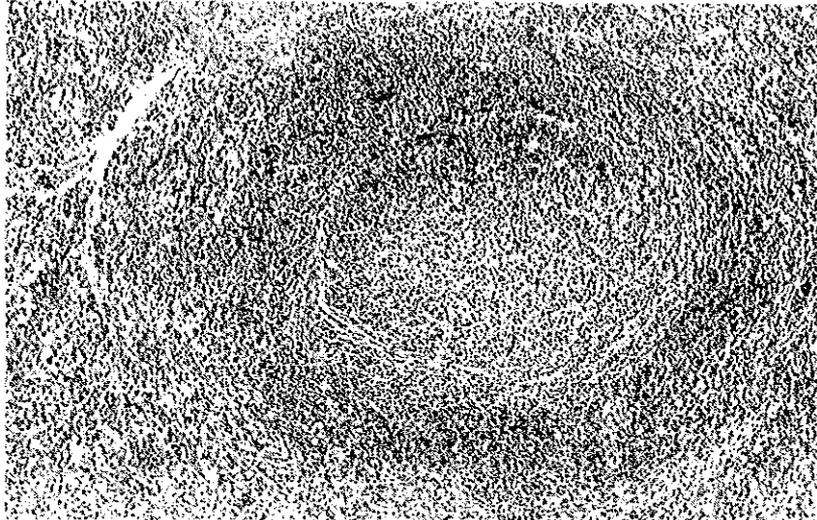

spleen

alfalfa group

Fig. 38



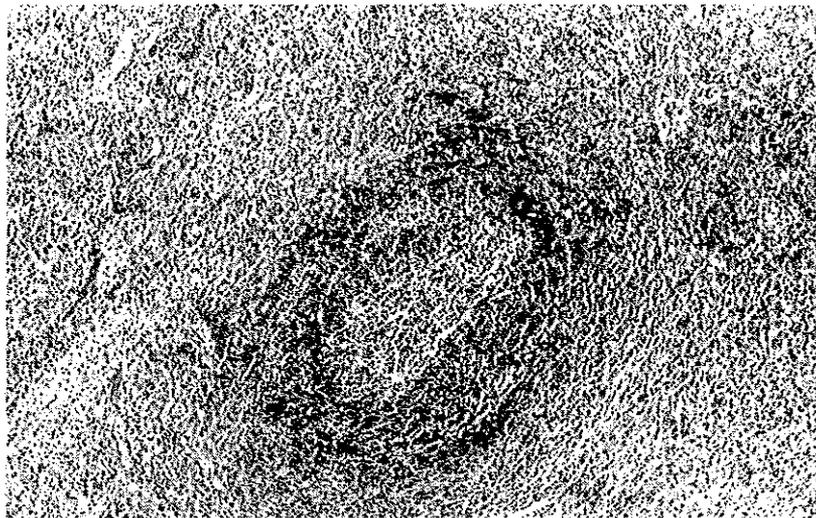

silage group

Fig. 39



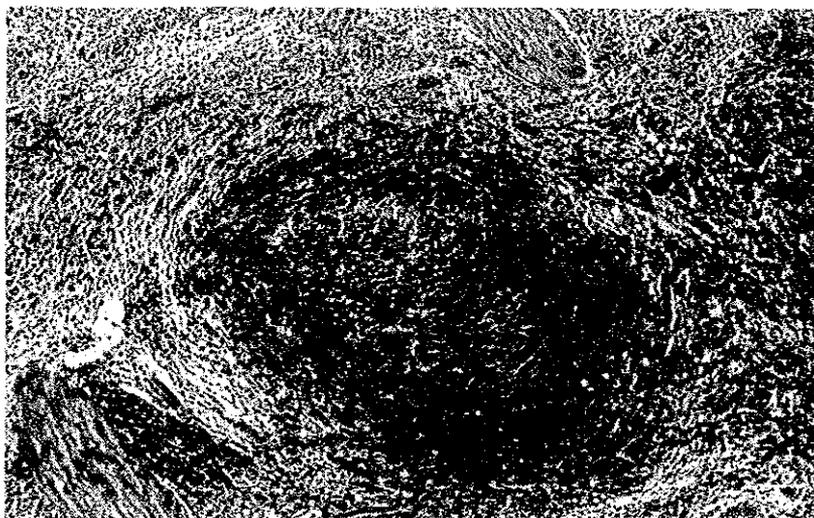

haylage group

Fig.40



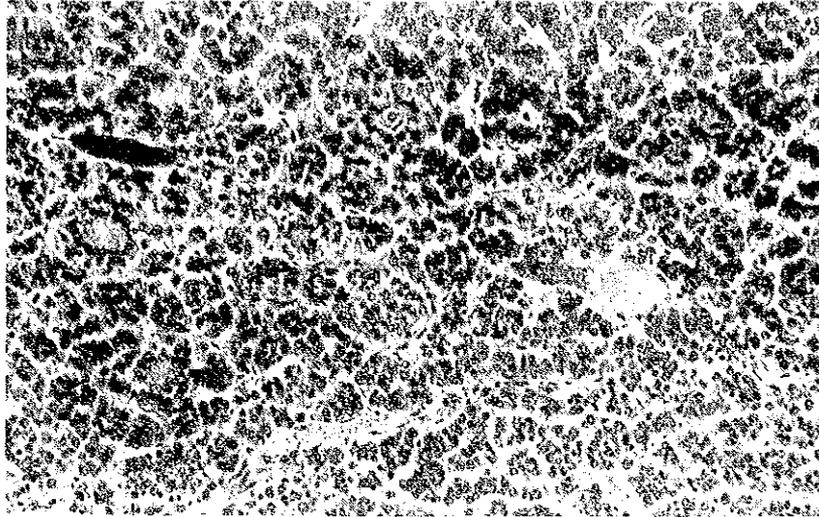

hypophysis

alfalfa group

Fig.41



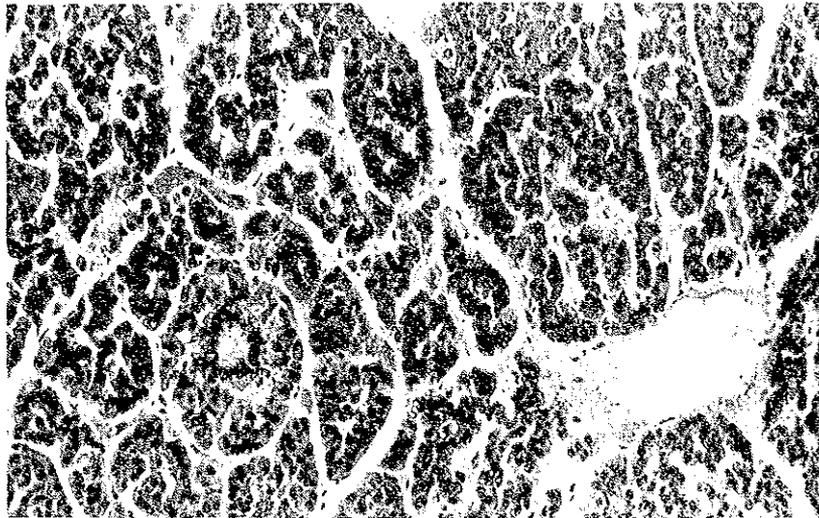

silage group

Fig.42



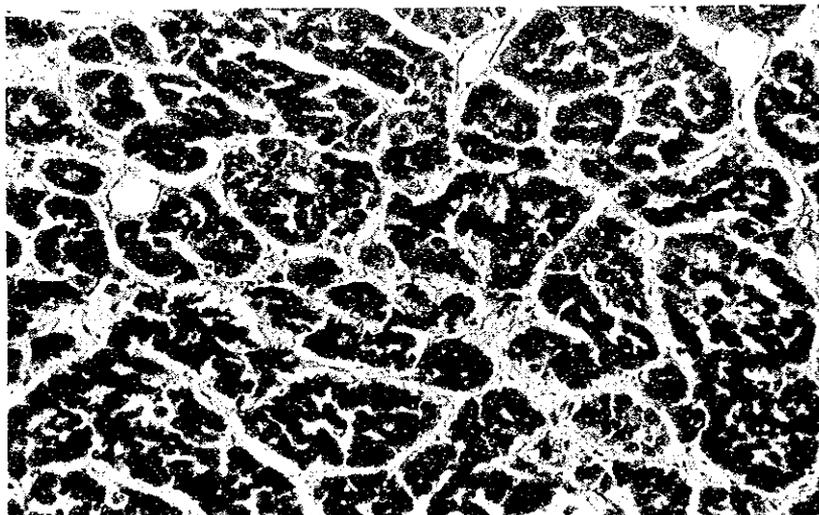

haylage group

Fig.43



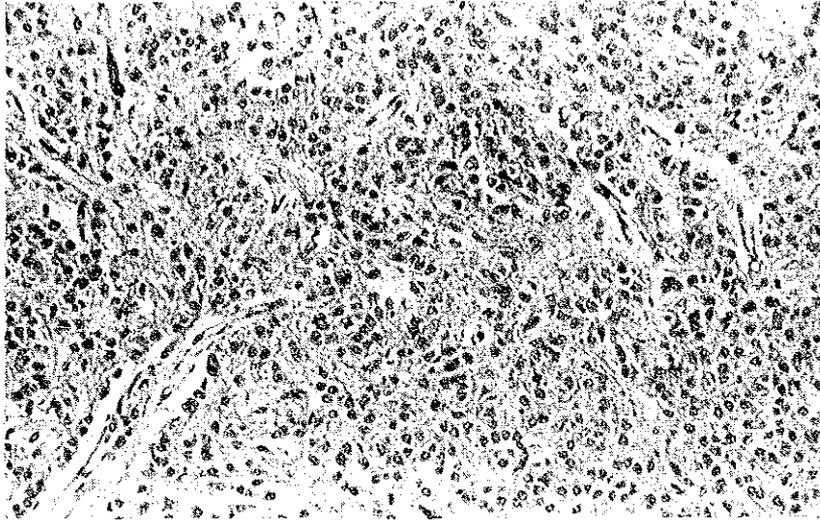

pineal
gland

alfalfa group

Fig.44



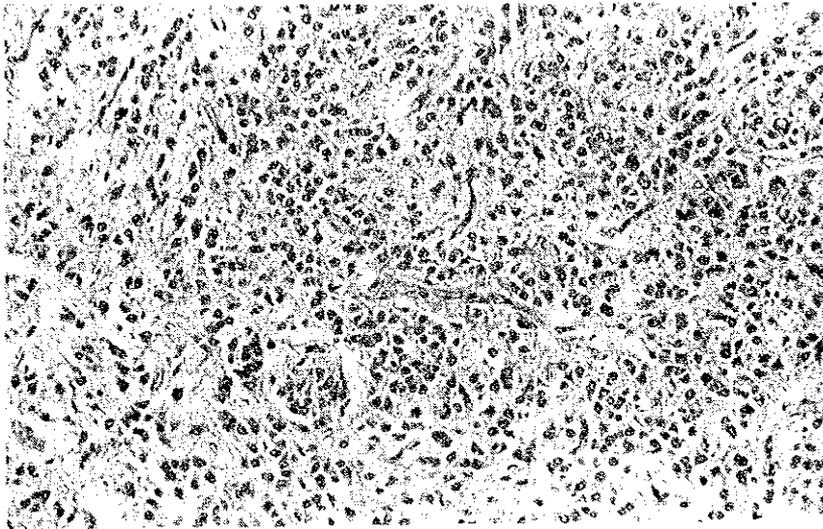

silage group

Fig.45



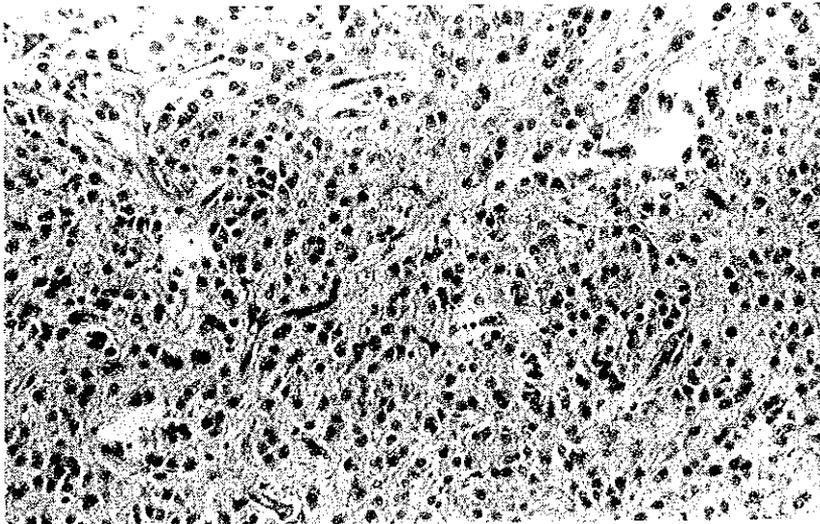

haylage group

Fig.46

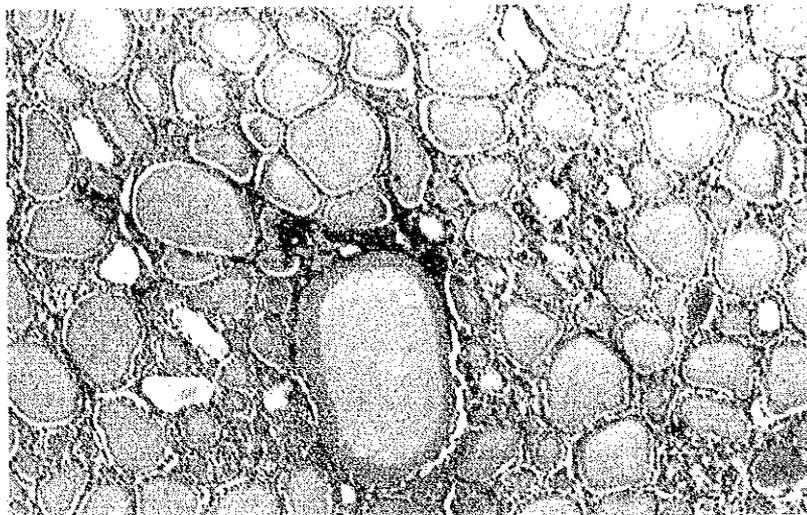

thyroid
gland

low magnification

alfalfa group

Fig.47



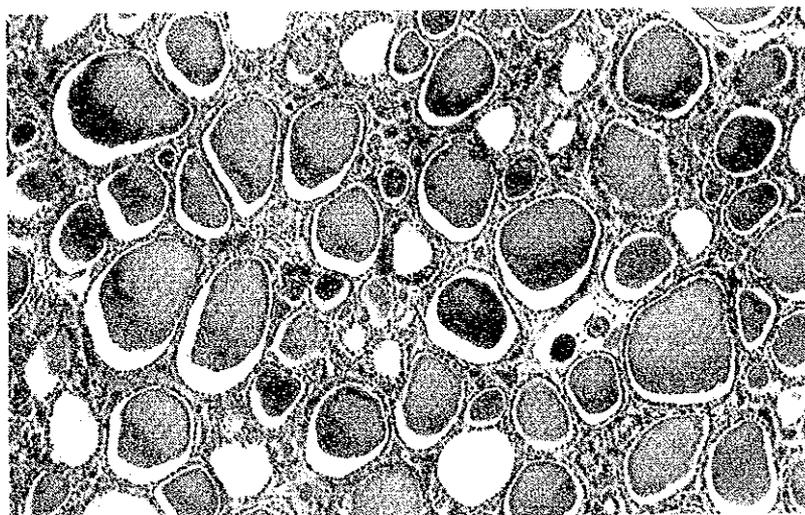

silage group

Fig.48



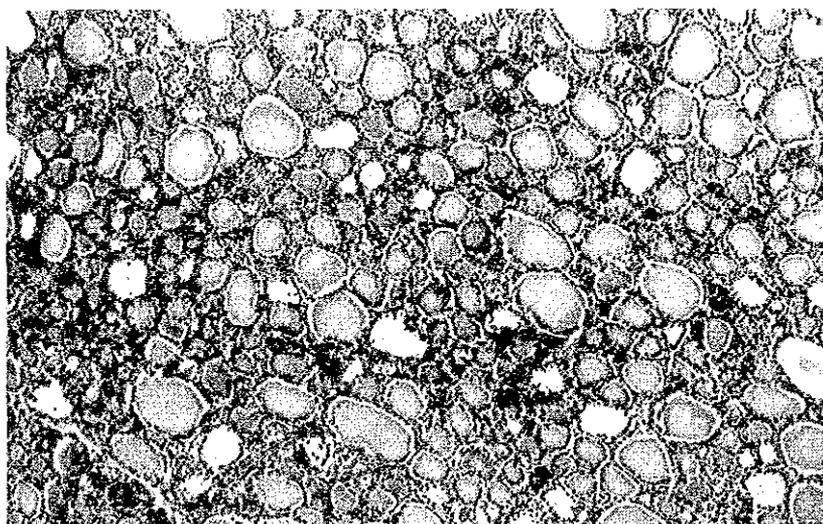

haylage group

atrophy of follicles(hypothyroidism)

Fig.49



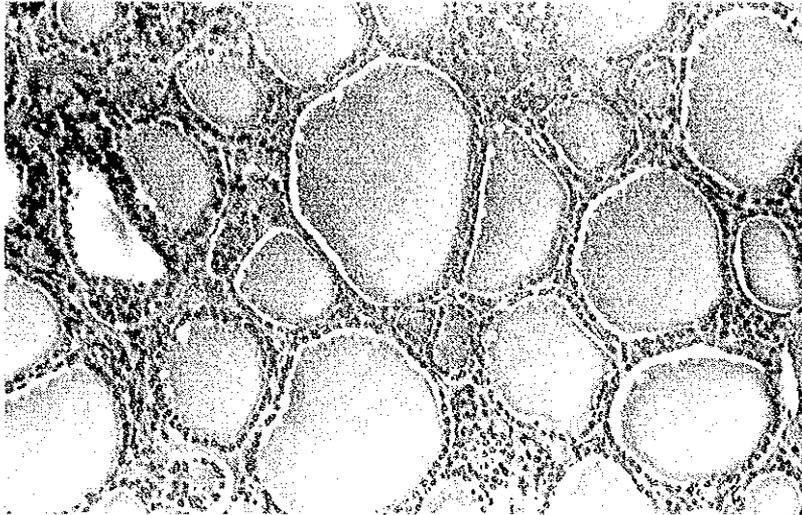

thyroid
gland
high magnification

alfalfa group

Fig.50



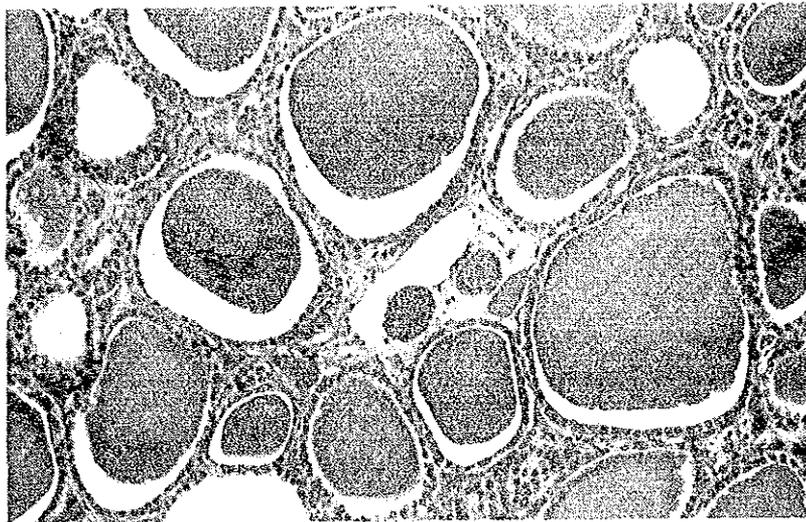

silage group

Fig.51



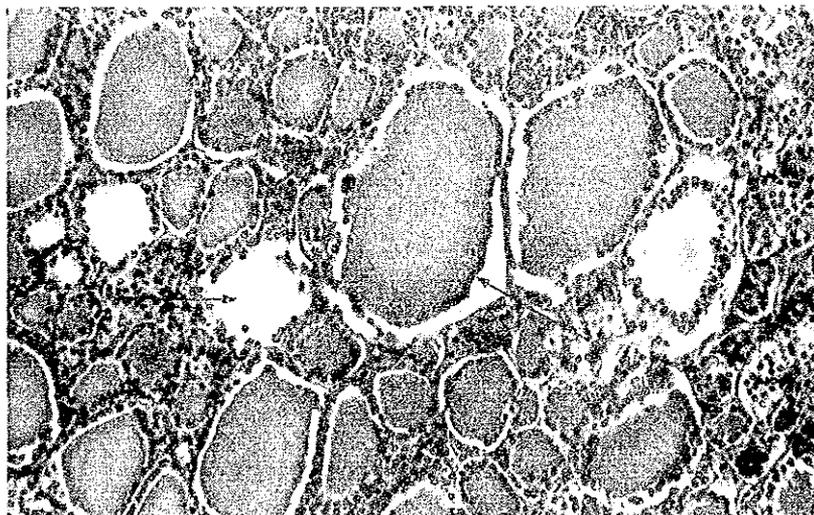

haylage group

Disappearance(left arrow) and degeneration(right arrow) of the follicles.

Fig.52

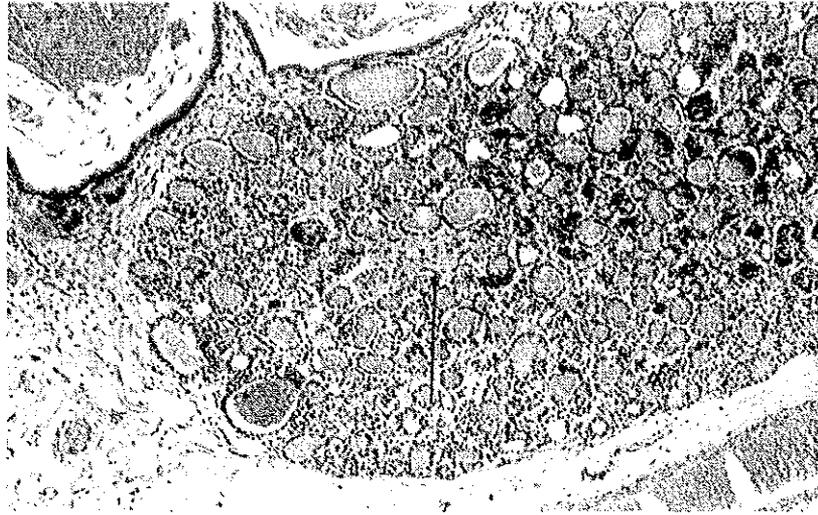

thyroid
gland

haylage group

Fibrosis of the thyroid gland(arrow).

Fig. 53



adrenal
gland

alfalfa group

Fig. 54



silage group

Fig. 55

Fig.56



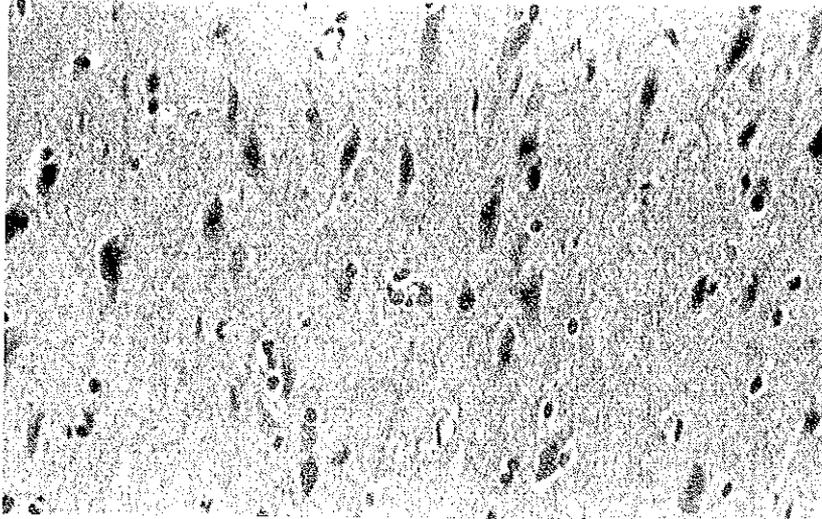

cerebrum

alfalfa group

Fig.57



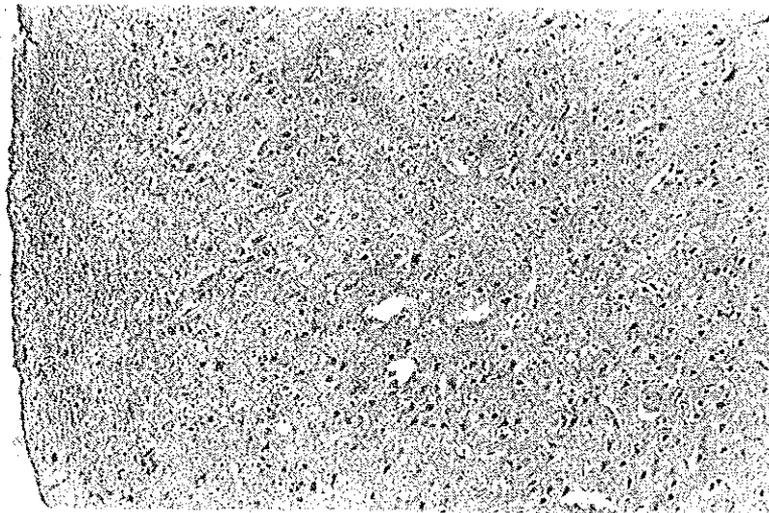

silage group

Fig.58



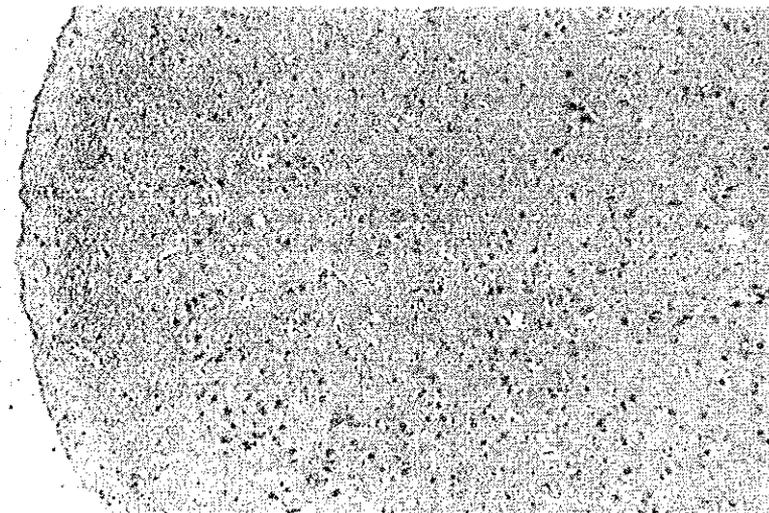

haylage group

Fig.59



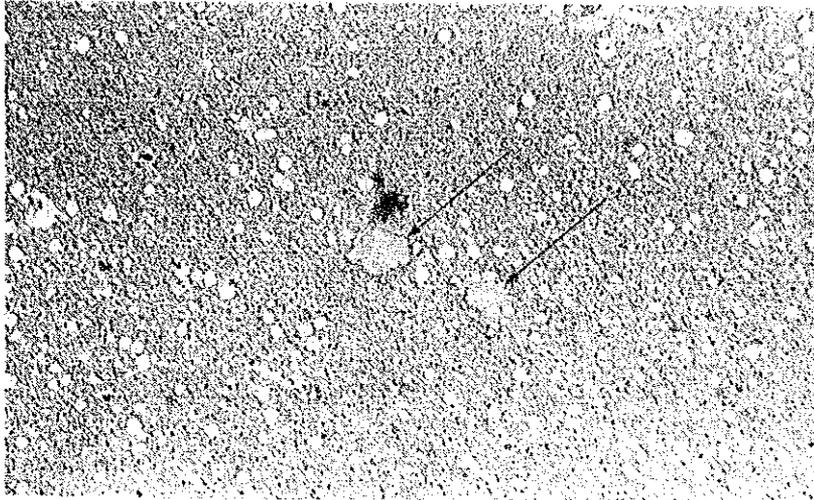

cerebrum

silage group

x 100

X-carpuscle

Fig.60



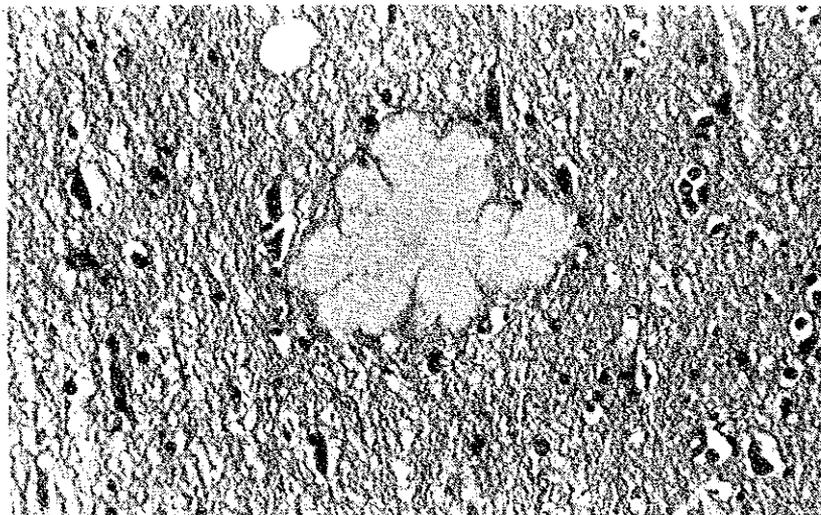

silage group

x 200

X-carpuscle

Fig.61

haylage group

x 100

X-carpuscle

Fig.62



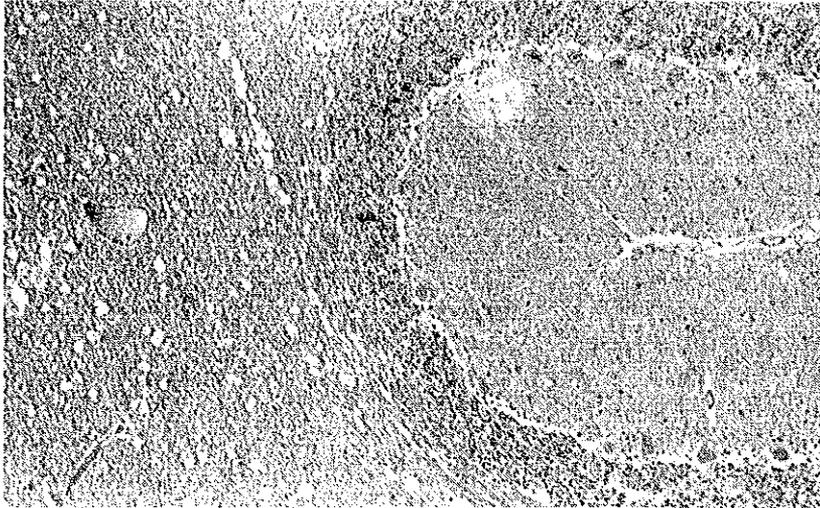

cerebellum

alfalfa group

Fig.63



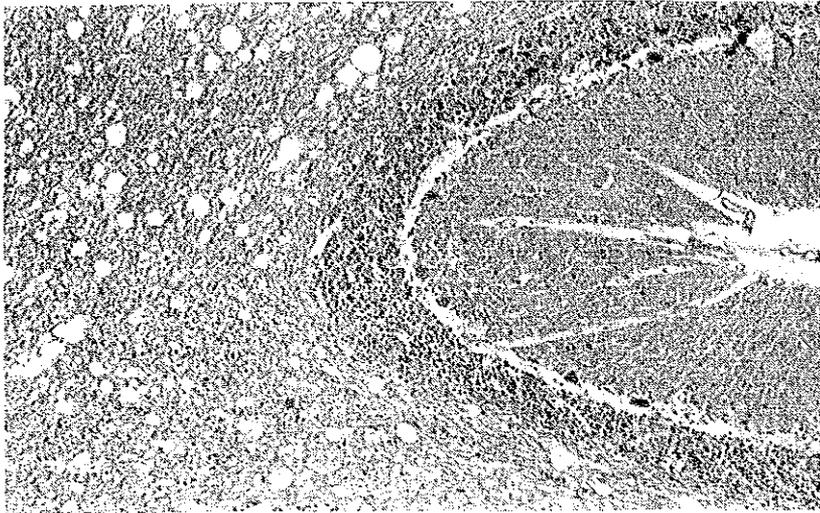

silage group

Fig.64



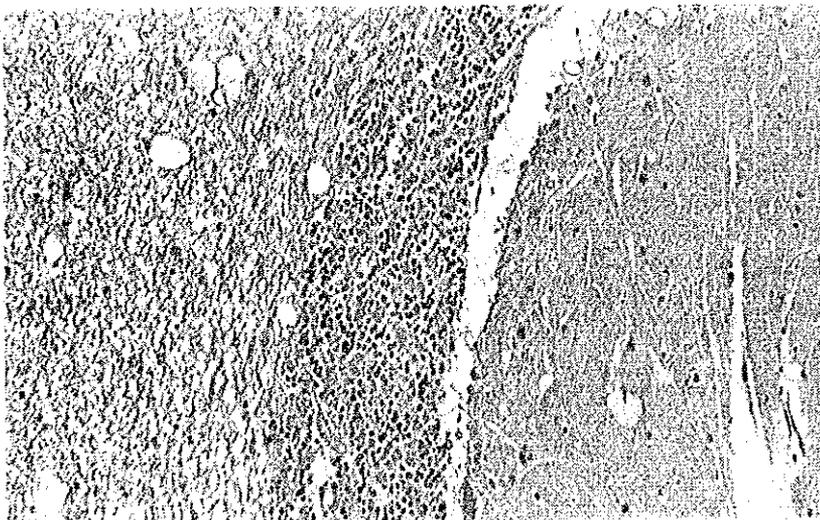

haylage group

Fig.65



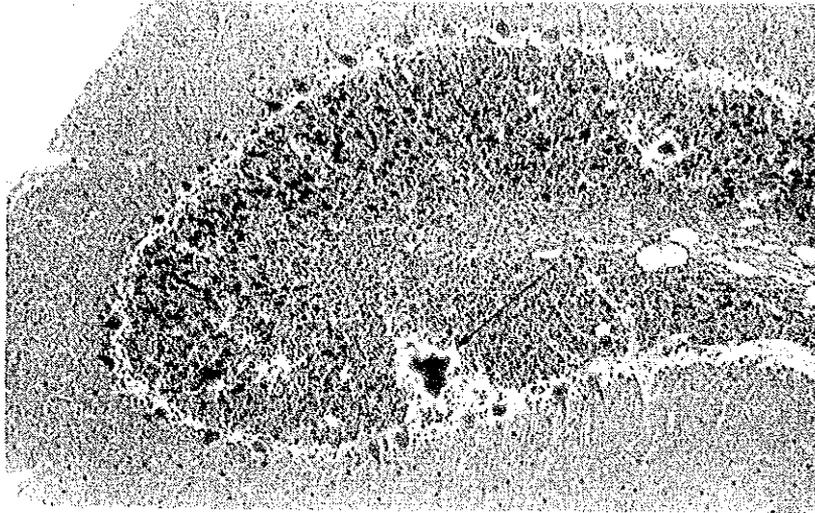

cerebellum

haylage group

x 50

portion of degeneration (arrow)

Fig.66

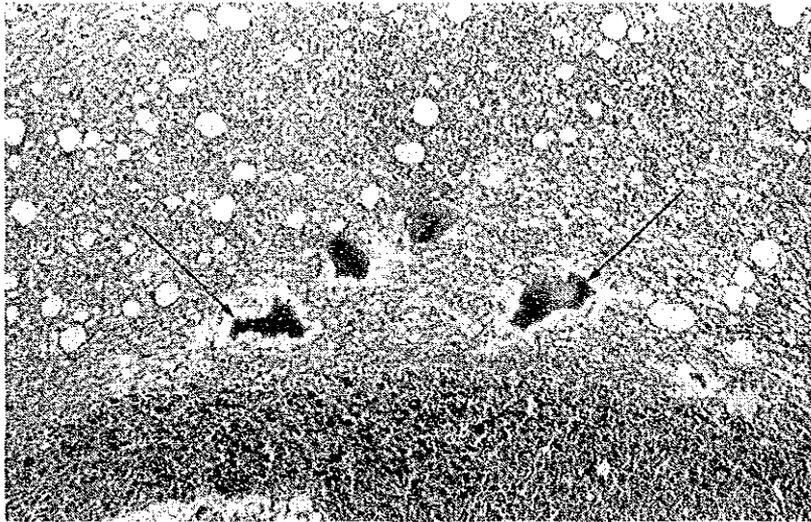

haylage group

x 100

portion of degeneration (arrow)

Fig.67



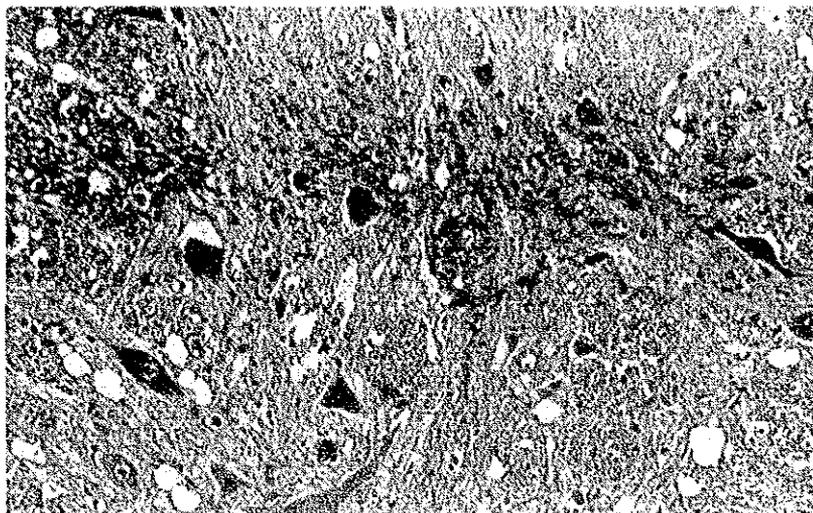

medulla
oblongata

alfalfa group

Fig.68



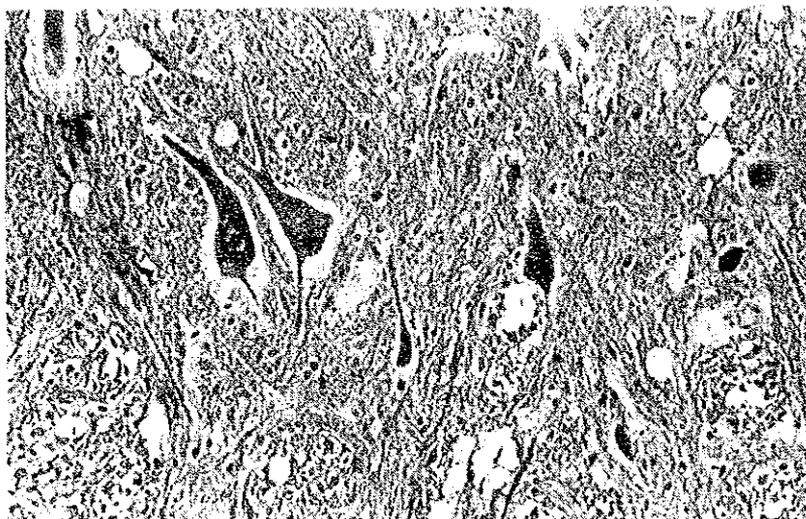

silage group

Fig.69



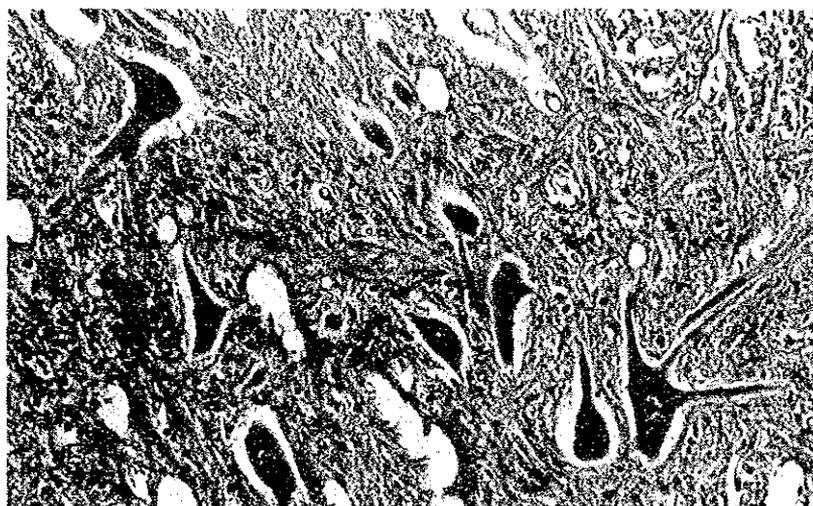

haylage group